



The Skeletal System



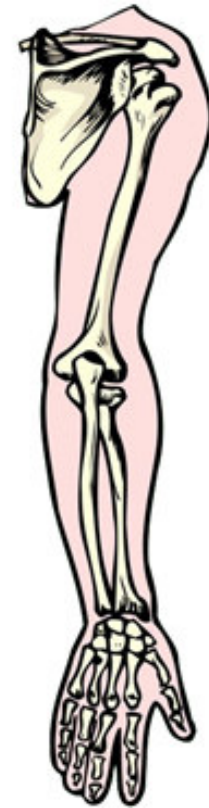

calcium

fibula

marrow

tendon

cartilage

humerus

radius

tibia

clavicle

joint

ribcage

ulna

coxal

ligament

scapula

vertebrae

cranium

mandible

sternum

vertebral column

femur